#### **Original Article**

# Morphological and Morphometric Analysis of Hypoglossal Canal in North Indian Dry Skulls and It's Significance in Cranial Base Surgeries

SHALINI KUMAR<sup>1</sup>, RANJANA VERMA<sup>2</sup>, ARPITA MAHAJAN RAI<sup>3</sup>, RAJ D MEHRA<sup>4</sup>

# ABSTRACT

**Introduction:** Hypoglossal Canal (HC) is a paired bony passage which is situated above the Occipital Condyle (OC) and transmits hypoglossal nerve and blood vessels. Studies on the osteotic variations of HC has been a field of considerable interest to research workers especially because of its clinical, radiological and surgical significance.

**Aim:** The aim of the present study was to analyze the morphological and morphometric features of HC and its topographical relationship with OC.

**Materials and Methods:** The present study was done on 50 human dry skulls. The HC was looked for presence of spur and septa along with its location in the canal and were classified into different types accordingly. The distance of extracranial and intracranial openings of HC from the posterior end of OC was measured by Sliding Vernier caliper. Angle of inclination of HC with the midsagittal plane was measured with the help of goniometer.

**Results:** In the present study, we observed osteotic variations in the HC in 52% skulls. The spur (Type 2) was seen in 28% and incomplete septa (Type 3) was noted in 26% skulls. In some cases, spur and septa were seen in different locations of same HC. However, complete septa (Type 4) were not observed in our study. Spur and septa, both were present more frequently on the left side. The external and internal distance of HC from posterior end of OC was more on the left side in comparison to the right side. The anterior angle of HC to the midsagittal plane is less in comparison to posterior angle in case of double internal opening of HC.

**Conclusion:** The present study regarding morphologic and morphometric analysis of HC and its relation to the OC will provide important information in North Indian population. It will enable effective and reliable surgical intervention in the area of HC and craniovertebral junction leading to better postoperative outcome.

# Keywords: Craniovertebral surgeries, Hypoglossal canal, Occipital condyle, Osteotic variations

# INTRODUCTION

The HC is directed anterolaterally and present above the OC at its junction of anterior one third and posterior two third. It transmits the hypoglossal nerve (which supplies the muscles of the tongue), meningeal branch of ascending pharyngeal artery and emissary vein (which connect the basilar plexus of veins to the internal jugular vein) [1,2]. The venous plexus is considered to be of great significance because it is the major source of venous drainage through the postsellar cranial cavity [3].

Lesions involving the HC are rare and usually benign. They include hypoglossal nerve schwannomas, posterior cranial fossa meningiomas and jugulo-tympanic paragangliomas. The decision to intervene surgically for these lesions is not only based on the tumour size and type but also on the anatomical variations of the HC [4]. Secondly, the extra and intradural tumours are frequently seen in the cranial base near foramen magnum and it poses a challenge to surgeons due to its deeper location. In the modern era with advancement of technology, Transcondylar Approach (TCA) has gained popularity which enables shorter and more direct route to the anterior part of pontomedullary junction with minimal brainstem retraction. The key point of this surgery includes drilling of the posterior part of OC which threatens opening of the HC [5]. Hence the neurosurgeons should be aware of morphological variations of the HC and its relationship to the OC. While going through the literature, we found scanty information regarding osteotic variations in the HC and its relationship with OC in North Indian population. Hence, the aim of the present study was to analyze the morphological and morphometric features of HC and its topographical relationship with OC.

# MATERIALS AND METHODS

The osteologic study was done on 50 adult dry human skulls (100 HC), obtained from the bone bank of the Department of Anatomy, Hamdard Institute of Medical Sciences and Research and Maulana Azad Medical College, New Delhi. Skulls with good condition i.e., intact HC and OC were selected and studied over a period of six months from January to June 2016.

#### Morphologic study

The morphological variability of HC in relation to the presence of spur, incomplete and complete septa was examined. We classified HC on the basis of these morphological variations into different types based on the classification suggested by Singh V et al., [4] and Paraskevas GK et al., 6].Our proposed classification is shown in [Table/Fig-1].

#### **Morphometric study**

Morphometric measurements were taken with the help of sliding Vernier caliper accurate to 0.01 mm. The inclination of the HC with the midsagittal plane was recorded with the help of goniometer. The following morphometric measurements were taken:

- 1. Distance of the extracranial opening of HC from the posterior end of the OC [Table/Fig-2a];
- Distance of the intracranial opening of HC from the posterior end of the OC (If two openings were present, then posterior opening i.e., closer to posterior end of OC was considered) [Table/Fig-2a];
- 3. Anterior angle of the HC: Angle of inclination of HC to the

midsagittal plane in case of Type I HC (no spur/septa) [Table/ Fig-2b]; Anterior opening in case of Type 3b HC [Table/Fig-2c];

 Posterior angle- Angle of inclination of HC with midsagittal plane through posterior opening in case of Type 3b HC [Table/ Fig-2c].

# **STATISTICAL ANALYSIS**

The statistical analysis was done using SPSS software. Descriptive statistics like range, mean, standard deviation were evaluated for all the parameters collected from the skulls. For all the analysis, p<0.05 was accepted as statistically significant, p<0.01 was accepted as highly significant.

# RESULTS

#### Morphologic study

The morphological variations of HC are described in [Table/Fig-3,4]. The spur and septa in the HC were observed in 52% skulls. In some

cases, spur and septa both were observed simultaneously in single HC. Type 2 HC was seen in 28% skulls and Type 3 HC in 26% skulls. Type 4 HC was not found in our study. Type 2 and Type 3 both had unilateral predominance with more frequency on left side.

#### **Morphometric study**

The morphometric study of HC and its distance from OC is shown in [Table/Fig-5]. The distance of external and internal openings of HC from posterior end of OC was more on the left side. The anterior angle of HC to the midsagittal plane was  $32.08\pm2.6$  on the right side and  $31.96\pm3.2$  on the left side. Posterior angle of HC to the midsagittal plane was  $33.5\pm3.1$  on the right side and  $35\pm4.7$  on the left side.

### DISCUSSION

HC is directed anterolaterally, surrounded by the OC inferiorly, the sphenoid portion of the clivus superomedially and the jugular foramen and jugular process of the occipital bone laterally [7-9]. The

Туре	Characteristics					
Type 1	No evidence of bony spur or septum					
Type 2	Spur in HC		Spur in HC A Spur present near external opening of HC			
		В	Spur present near internal opening of HC	Type 2b HC		
		С	Spur present in the middle part of HC	Type 2c HC		
Туре З	Incomplete septa	А	Septa present near external opening dividing it into double external opening	Type 3a HC		
	dividing a portion of HC into two parts	В	Septa present near internal opening dividing itinto double internal opening	Type 3b HC		
		С	Septa present in the middle part dividing a portion of HC into two	Type 3c HC		
Type 4	Complete septa dividing whole HC into two parts					

[Table/Fig-1]: Classification of morphological variations in the HC into different types

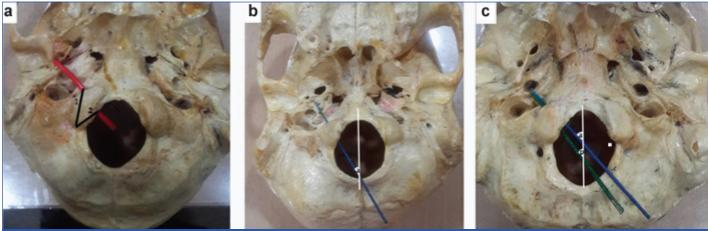

[Table/Fig-2]: Showing distance of posterior end of OC to the external and internal openings of HC and angle of inclination of HC with the midsagittal plane; a) 1. distance of posterior end of OC to the external opening of HC, 2. distance of posterior end of OC to the internal opening of HC; b) 1. angle of inclination of HC to the midsagittal plane [blue probe in the HC]; c) a- anterior angle of inclination of HC to the midsagittal plane [blue probe in the HC]; c) a- anterior angle of inclination of HC to the midsagittal plane, p- posterior angle of inclination of HC to the midsagittal plane [blue probe in the anterior opening of HC and green probe in the posterior opening of HC in case of double internal opening].

SI no.	Туре		n=Number of skulls							
1.	Type 1		24							
2.				Unila	ateral		Dila	de vel		
			Right		Left		- Bilateral			
	Type 2 (Spur)		N	%	N	%	N	%	- 28%*	
	Type 2 (Spur)	i ype z (opui)	а	2	4	-		2	4	2070
		b	2	4	4	8	2	4		
		с	-		2	4	-			
3.	Туре 3	а	-		2	4	-			
	(Incomplete	b	-		3	6	5	10	26%*	
	septa)	с	2	4	1	2	-			
4.	Type 4 (Complete septa)		-		-		-		Absent	
	[Table/Fig-3]: Morphological parameters of HC- Frequency of osteotic variations in HC and its distribution in 50 dry skulls. * In some cases, spur and septa were seen in same skull at different locations of HC									

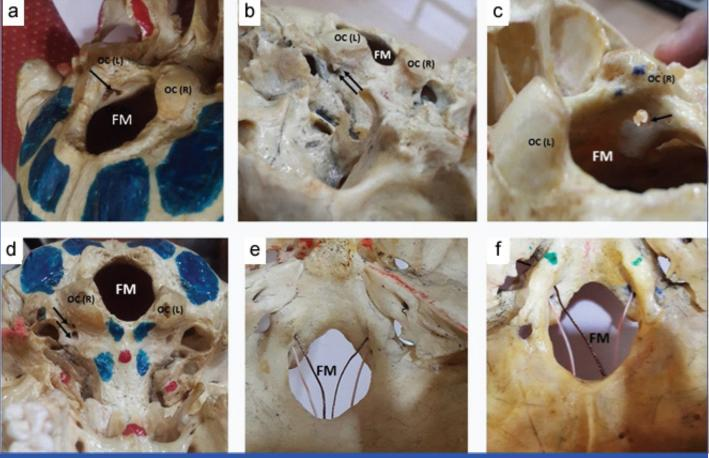

[Table/Fig-4]: Showing osteotic variations in the HC: a)- Spur near internal opening of HC (Type 2B); b) Spur near external opening of HC (Type 2A); c) Spur in the middle of HC (Type 2C); d) Incomplete septa in the HC near external opening forming double external opening of HC (Type 3A) (Unilateral); e) Bilateral incomplete septa in the HC near external opening forming double external opening of HC (Type 3A) (Unilateral); e) Bilateral incomplete septa in the HC near internal opening forming double internal opening of HC (Type 3B); f) Unilateral incomplete septa in the HC near internal opening forming double internal opening of HC (Type 3B); f) Unilateral incomplete septa in the HC near internal opening forming double internal opening of HC (Type 3B); f) Unilateral incomplete septa in the HC near internal opening forming double internal opening of HC (Type 3B); f) Unilateral incomplete septa in the HC near internal opening forming double internal opening of HC (Type 3B); f) Unilateral incomplete septa in the HC near internal opening forming double internal opening of HC (Type 3B); OC(L)- occipital condyle left, OC(R)- occipital condyle right, FM- foramen magnum, arrow- showing spur or septa in the HC.

SI. No	Parameters	Right Total (n=50)		Left Total (n=50)				
						p-value		
		Range	Mean±(SD)	Range	Mean±(SD)			
1.	Distance of posterior end of OC from external opening of HC (mm)	6.3-19.4	13.83±2.9	11.3-19.7	15.02±1.9	0.006*		
2.	Distance of posterior end of OC from internal opening of HC (mm)	5.3-19.1	10.66±2.7	7.5-20.1	11.89±2.9	0.010*		
3	Anterior angle of inclination of HC to midsagittal plane (in degree)**	28-34	32.08±2.6	26-40	31.96±3.2	0.56		
	Posterior angle of inclination of HC to midsagittal plane (in degree)***	29-36	33.5±3.1	29-42	35±4.7	0.87		
[Table/Fig-5]: Morphometric parameters of HC-1,2. Distance of the posterior end of OC from external and internal opening of HC. 3. Angle of Inclination of the HC with the midsagittal plane. * Significant p < 0.05, **in case of double internal opening of HC (type 3), anterior opening was considered alongwith the single internal opening of the HC (Type 1 and Type 2), *** in case of double internal								

opening of HC (type 3), posterior opening was considered

osteotic variations of HC is clinically significant in view of delicate neurovascular structures traversing through it. The spurs and septa in the canal will divide it into compartments which may compress these structures. Signs of venous compression appear earlier as compared to the neural deficity [10]. The tumours like hypoglossal nerve schwannomas, posterior cranial fossa meningiomas and jugulo-tympanic paragangliomas are common in HC [4]. Any osteotic variations in HC will further complicate these situations compelling surgeons to be well aware of such variations.

The lesions that are commonly encountered around the foramen magnum, lower clivus, and ventral aspect of the upper cervical spine include intra and extradural tumours, vascular lesions of the vertebral artery and congenital lesions [11]. Different surgical approaches like ventral and dorsal to OC were taken into consideration but the ventral approach was linked with unacceptably high mortality and morbidity rates and incomplete tumour removal [6]. Now-a-days, TCA has been used more frequently which enables shorter and more direct route to the anterior part of pontomedullary junction with minimal brainstem retraction. It requires drilling of the posterior part of the OC which endangers the opening of the HC leading to the damage of the neurovascular structures [10]. For these reasons, surgeons should know the osteotic variations in HC and the topographic relationship between the HC and the area of the OC to be removed.

The morphological study of incidence of spur and septa in the HC was compared to other studies in [Table/Fig-6]. Spur and septa both were more frequent on the left side in our study while Paraskevas GK et al., [6] in Greek population observed variations more frequently on the right side. In the present study, the spur was observed in 28% of skulls which was comparable to the findings of Paraskevas GK et al., (18.96%) and Bastianini A et al., (35%) but Singh V et al., reported 4.32% in Indian population which is lower as compared to our study [4,6,12]. The incomplete septa were seen in 26% skulls, out of which in 16% skulls it was near internal opening of HC, 6% in the midway and 4% near the external opening. Incomplete septa were also reported by Singh V et al., near internal opening in 11.36% but they did not find any septa near external opening of HC. None of the researchers had reported the presence of septa in the middle of

		No. of skulls	Spur	Double HC					
Researchers & year	Population			I					
				Intra cranial opening	Midway	Extra cranial pening	Complete septa**		
Present study	North Indian	50	28%	16%	6%	4%	Nil		
Paraskevas GK et al., [6]	Greek	116	18.96%	19.83%	Nil	Nil	1.72%		
Bastianini A et al., [12]	Sienese	300	35%	15-30%	Nil	Nil	1-3%		
Singh V et al., [4]	Indian	625	4.32%	11.36%	Nil	Nil	Nil		
Zaidi SHH et al., [13]	North Indian	40	-	12.5%	Nil	Nil	Nil		
Nikumbh RD et al., [14]	Indian	100	-	28%	Nil	Nil	Nil		
Muthukumar N et al., [15]	South Indian	50	-	30%	Nil	Nil	Nil		
Katsuta T et al., [10]	US and Indian	30 sides	-	10%	Nil	Nil	Nil		
Natsis K et al., [16]	Greek	143	-	25.5%	Nil	Nil	Nil		
Avci E et al., [17]	Turkish	30	-	30%	Nil	Nil	Nil		

\*, \*\* Incomplete and complete septa will divide HC into double HC partially and completely respectively

Researchers	Population	No. of Skulls	Distance of Posterior End of OC to the Internal Openin					
			Range	Average Distance				
Present study	North Indian	50	5-20 mm	11.3 mm				
Muthukumar N et al., [15]	South Indian	50	9-16 mm	12.2 mm				
Kalthur SG et al., [22]	South Indian	71	5-10 mm	7.5 mm				
Parvindokhtb et al., [21]	Iranian	26	9-14 mm	11.42 mm				
Kizilkanat ED et al., [20]	Turkish, Caucasian	59	-	12.3 mm				
Wen HT et al., [5]	USA	12	06-10 mm	08.4 mm				
Avci E et al., [17]	Turkish	30	-	9.9 mm				
[Table/Fig-7]: Comparison of the distance of posterior end of OC to the internal opening of HC with previous studies.								

	Population	No. of skulls	Angle of HC to midsagittal plane					
Researchers & year			Anterior angle	Posterior angle				
Present study	North Indian	50	32°	34° (R) and 35° (L)				
Muthukumar N et al., (2005) [15]	South Indian	50	49°					
Paraskevas GK et al., (2009) [6]	Greek	116	42.3° (R) and 32.4° (L)					

[Table/Fig-8]: Comparison of the angle of HC to midsagittal plane with previous studies.

HC. The total number of incomplete septa in our study was similar when compared to study by Paraskevas GK et al., (19.86%) and Bastianini A et al., (15-30%). Complete septa were not seen in our study like Singh V et al., but it has been reported by Paraskevas GK et al., and Bastianini A et al., ranging from 1-3% [4,6,12]. Other authors like Zaidi SHH et al.,, Nikumbh RD et al.,, Muthukumar N et al., in Indian population, Katsuta T et al., in US and Indian population, Natsis K et al., in Greek population and Avci E et al., in Turkish population reported the septa and double HC in 10-30% skulls but none of them mentioned the location and extent of septa [10,13-17]. HC develops by fusion of occipital sclerotome and process of occipital chondrification at stage 17 mm while development of hypoglossal nerve occurs at stage 12 mm. Developmentally the nerve originates from several segments forming rootlets which enter into hypoglossal foramen and get enveloped in fibrous sheath to form two or more nerve bundles hence, explaining the canal into two or more compartments. Most of the skull bones are derived from neural crest mesenchyme and any defect in molecular regulation of these cells through HOX genes via fibroblastic growth factors may be the causative factor of duplication of the HC [18,19].

The location of the extracranial and intracranial openings of the HC may affect the lateral approaches to the craniovertebral junction. The distance between the HC and the posterior border of the OC is critical. This measurement gives an indication about the maximum amount of resectable condyle without entering the HC. In the present study, the mean distance of posterior end of OC from external and internal opening of HC was 14.4 mm and 11.3 mm respectively. Similar to our study, Muthukumar N et al., Kizilkanat ED et al., and

Parvindokht B et al., reported that the distance from the intracranial end of the HC to the posterior margin of the OC ranges from 11.42 mm-12.3 mm [15,20,21]. On the other hand, Kalthur SG et al., Wen HT et al., and Avci E et al., reported the distances lower than our findings [Table/Fig-7] [5,17,22].

In our study, the anterior angle of inclination of HC to the midsagittal plane was less as compared to the posterior angle of inclination in case of double internal opening. The angle of inclination reported by Muthukumar N et al., and Paraskevas GK et al., was higher as compared to our study [Table/Fig-8] [15,6].

### LIMITATION

The limitation of our study is that the age and gender of the skulls is not known which could be a factor that affect the morphology of the HC. We did only osteological study but radiological techniques can also be applied. In addition, we did not consider the pathological skulls, so we could not estimate how the degenerative forces can affect the morphology and morphometry of HC and surrounding areas.

### CONCLUSION

Our study has confirmed the presence of spur/septa in HC in more than half of the skulls of North Indian population studied which is higher as compared to other studies. Unilateral variations were more frequent and especially on the left side. The distance of posterior part of OC to the internal opening of HC was 11 mm which can be drilled safely during TCA. In addition, angle of inclination of HC to the midsagittal plane was also measured. Awareness of morphologic and morphometric variations of HC will further help the neurosurgeons in performing surgeries in this area with minimal damage to neurovascular structures in the HC. We believe use of preoperative imaging studies can be helpful in studying the abovementioned features in an individual and thus, can help the surgeon in choosing the correct approach and the extent of bony resection.

# REFERENCES

- DeGusta D, Gilbert WH, Turner SP. Hypoglossal canal size and hominid speech. Proc Natl Acad Sci USA. 1999;96(4):1800-04.
- [2] Standring S, Editor. Gray's Anatomy: The Anatomical Basis of Clinical Practice. 40<sup>th</sup> ed. Scotland: Churchill Livingstone Elsevier; 2008.
- [3] Lang J, Hornung G. The hypoglossal channel and its contents in the posterolateral access to the petroclival area. Neurochirurgia. 1993;36(3):75-80.
- [4] Singh V, Sethi R, Kharb P, Singh R. Bridging pattern of hypoglossal canal-Reclassified. J Anat Soc India. 2014;63:S31-S34.
- [5] Wen HT, RhotonJr AL, Katsuta T, de Oliveira E. Microsurgical anatomy of the transcondylar, supracondylar and paracondylar extensions of the far-lateral approach. J Neurosurg. 1997;87(4):555-85.
- [6] Paraskevas GK, Tsitsopoulos PP, Papaziogas B, Kitsoulis P, Spanidou S, Tsitsopoulos P. Osseous variations of the hypoglossal canal area. Med Sci Monit. 2009;15(3):BR75-83.
- [7] Voyvodic F, Whyte A, Slavotinek J. The hypoglossal canal: Normal MR enhancement pattern. Am J Neuroradiol. 1995;16(8):1707–10.
- [8] Tatagiba M, Koerbel A, Roser F. The midline subtonsillar approach to the hypoglossal canal: surgical anatomy and clinical application. Acta Neurochir (Wien). 2006;148:965-69.
- [9] Rhoton Al Jr. The far-lateral approach and its transcondylar, supracondylar and paracondylar extensions. Neurosurgery. 2000;47(3 Suppl.):S195–209.
- [10] Katsuta T, Matsushima T, Wen HT, Rhoton AL. Trajectory of the hypoglossal nerve in the hypoglossal canal: Significance for the trancondylar approach.

PARTICULARS OF CONTRIBUTORS:

- 1. Assistant Professor, Department of Anatomy, HIMSR, Jamia Hamdard, New Delhi, India.
- 2. Associate Professor, Department of Anatomy, HIMSR, Jamia Hamdard, New Delhi, India.
- 3. Assistant Professor, Department of Anatomy, HIMSR, Jamia Hamdard, New Delhi, India.
- 4. Professor, Department of Anatomy, HIMSR, Jamia Hamdard, New Delhi, India.

# NAME, ADDRESS, E-MAIL ID OF THE CORRESPONDING AUTHOR: Dr. Ranjana Verma,

Flat no 705 Oasis Emerald Heights, Ramprastha Greens, Sec-7, Vaishali , Ghaziabad-201010, Uttar Pradesh, India. E-mail: drabhasinha@gmail.com

FINANCIAL OR OTHER COMPETING INTERESTS: None.

Neurol Med Chir (Tokyo). 2000;40:206–10.

[11] Babu RP, Sekhar LN, Wright DC. Extreme lateral transcondylar approach: technical improvements and lessons learned. J Neurosurg. 1994;81:49–59.

- [12] Bastianini A, Guidotti A, Hauser G, De Stefano GF. Variations in the method of the division of the hypoglossal canal in Sienese skulls of known age and sex. Acta Anat. 1985;123:21–24.
- [13] Zaidi SHH, Gupta R, Usman N. A Study of Hypoglossal Canal in North Indian Crania. J Anat Soc India. 2011;60(2):224-26.
- [14] Nikumbh RD, Nikumbh D, Karambelkar RR. Morphological study of hypoglossal canal and its anatomical variation. Int J Health Sci Res. 2013;3(6):54-58.
- [15] Muthukumar N, Swaminathan R, Venkatesh G, Bhanumathy SP. A morphometric analysis of the foramen magnum region as it relates to the transcondylar approach. Acta Neurochir (Wien). 2005;147(8):889-95.
- [16] Natsis K, Piagkou M, Skotsimara G, Piagkos G, Skandalakis P. A morphometric, anatomical and comparative study of the foramen magnum region in a Greek population. Surg Radiol Anat. 2013;35(10):925-34.
- [17] Avci E, Dagtekin A, Ozturk AH, Kara E, Ozturk NC, Uluc K, et al. Anatomical variations of the foramen magnum, occipital condyle and jugular tubercle. Turk Neurosurg. 2011;21:181–90.
- [18] Sethi R, Singh V. Incidence of carotico clinoid canal in north Indian skulls with its clinical & medicolegal significance. J Indo-Pacific Acad Forensic Odontol. 2011;2(2):43-45.
- [19] Saddler TW. Langman's Medical Embryology, Development of Head & Neck. Philadelphia, USA: Wolter and Kluwer; 11th ed. 2009;265-291.
- [20] Kizilkanat ED, Boyan N, Soames R, Oguz O. Morphometry of the hypoglossal canal, occipital condyle and foramen magnum. Neurosurgery. 2006;16(3):121-25.
- [21] Parvindokht B, Reza DM, Saeid B. Morphometric analysis of hypoglossal canal of the occipital bone in Iranian dry skulls. J Craniovert Jun spine. 2015;6(3):111-14.
- [22] Kalthur SG, Padmashali S, Gupta C, Dsouza AS. Anatomic study of the occipital condyle and its surgical implications in transcondylar approach. J Craniovert Jun spine. 2014;5(2):71-77.

Date of Submission: Sep 22, 2016 Date of Peer Review: Oct 24, 2016 Date of Acceptance: Nov 21, 2016 Date of Publishing: Mar 01, 2017